

Smokey vs. the Coyote

(Continuation of the article by Carole Fry Owen)

Warning, the photos are graphic and can be disturbing.

For those of you that want to truly understand Smokey's terrible condition, the following photos will show the dire medical predicament he was in.



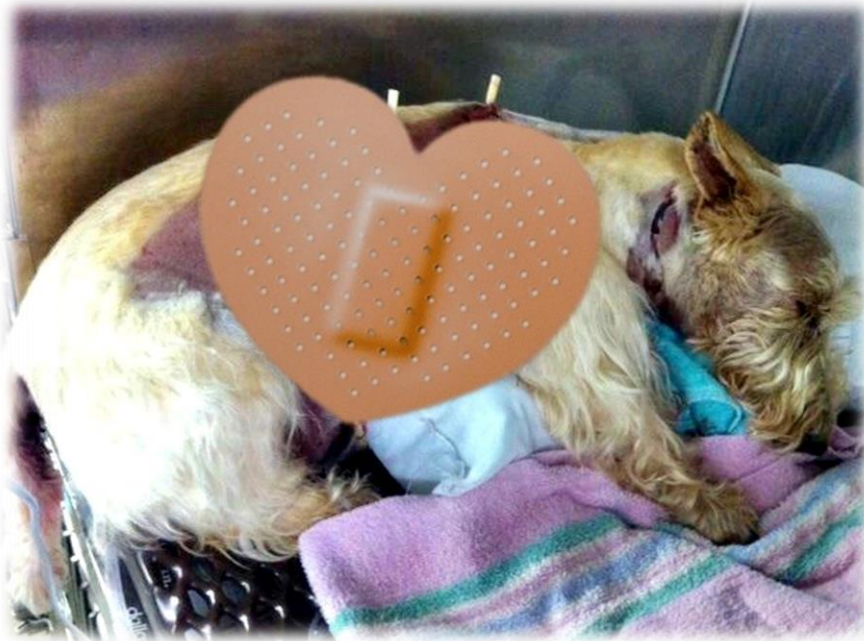

Continue





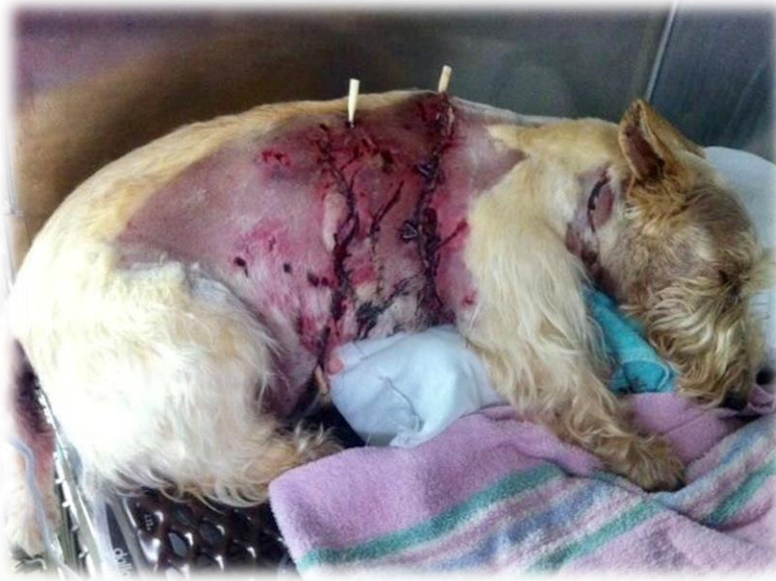

Smokey, after initial repair of coyote wounds, April 2014.



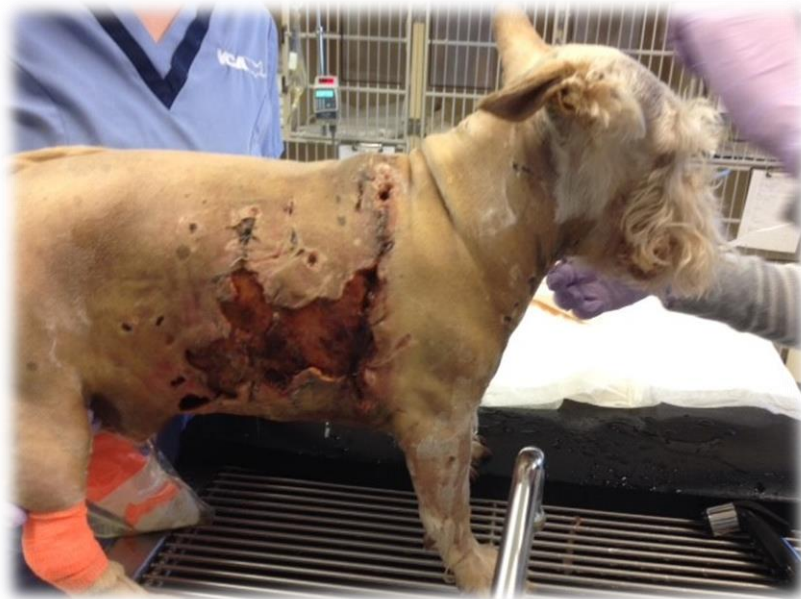

**Smokey after debridement (removal of dead, rotten skin) at Dallas specialty clinic.
April 2014.**

Photo, Animal Diagnostic Clinic, Dallas



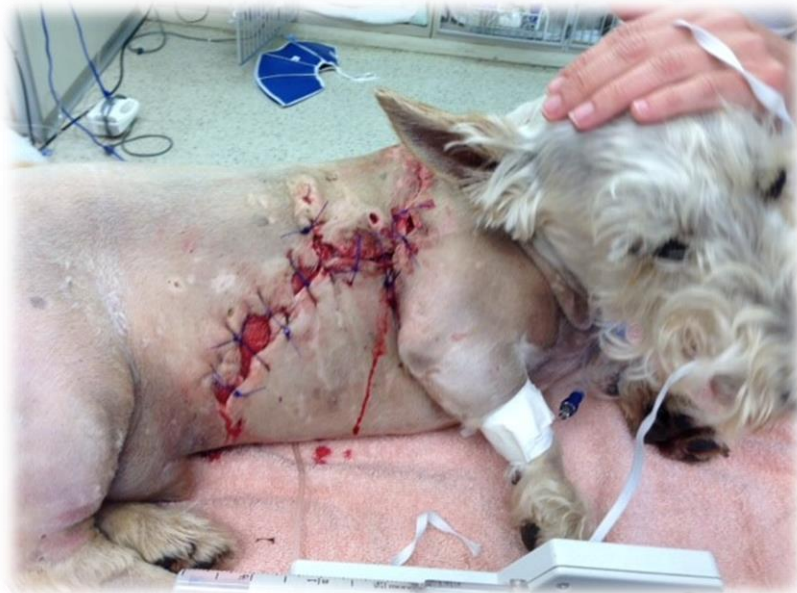

Additional surgery was needed to close Smokey's wounds after debridement.

April 2014.

Photo, Animal Diagnostic Clinic, Dallas



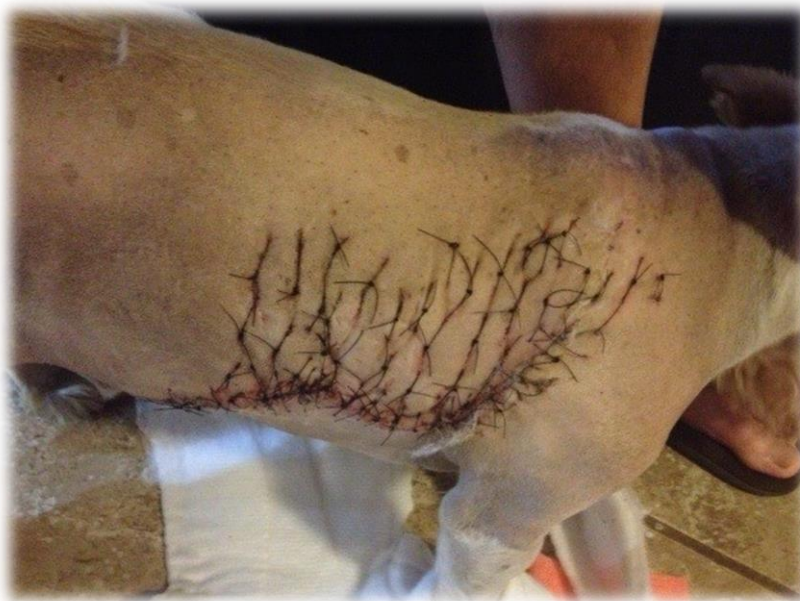

Fine tuning Smokey's wounds, the last surgery—Smokey's Frankenstein look.

April 2014.

Photo, Jones Family



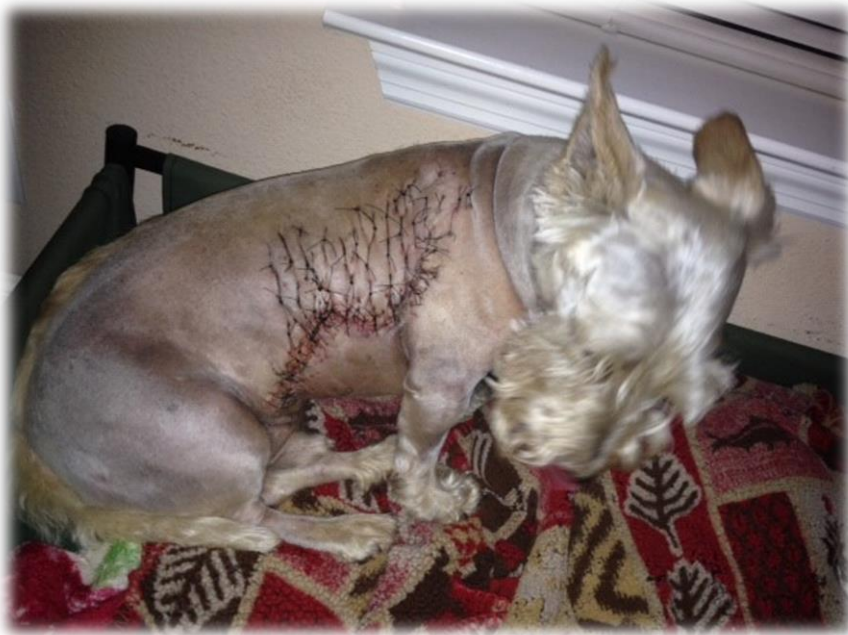

**Smokey, stitches and more stitches, after his last surgery.
April 2014.
Photo, Jones Family**



Happy Smokey!